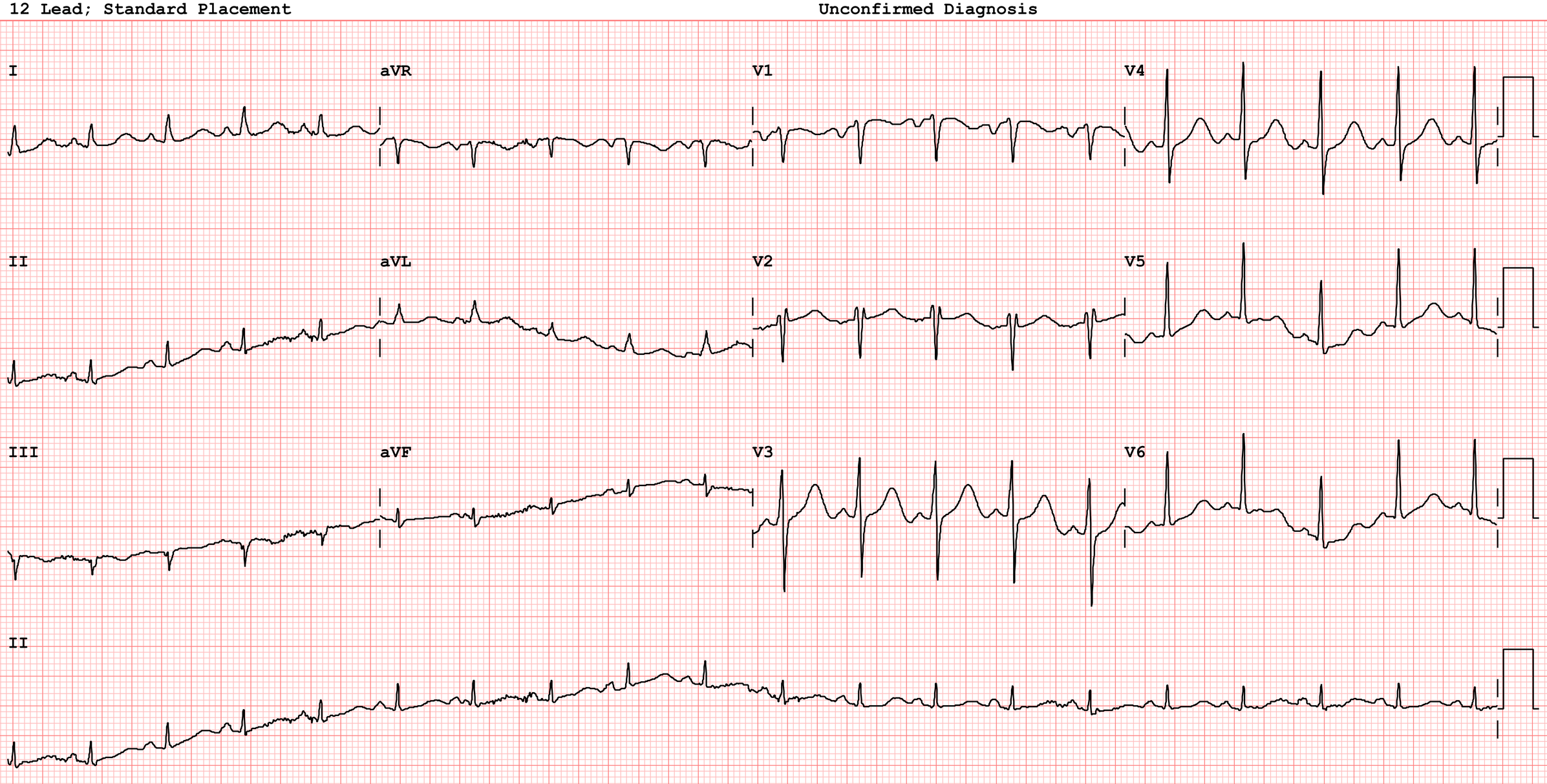
YAKUB BABA 24/05/2021 17:05:52

50 Years Male SRINIVASA HEART CENTRE,HNK,WGL.

Rate	116	. SINUS TACHYCARDIA.....rate> 99
RR	517	. PROBABLE LEFT ATRIAL ENLARGEMENT.....P >50mS, <-0.10mV V1
PR	111	. LOW VOLTAGE, EXTREMITY LEADS.....all extremity leads <0.5mV
QRSD	89	. RSR' IN V1 OR V2, PROBABLY NORMAL VARIANT.....small R' only
QT	426	. NONSPECIFIC T ABNRM, ANTEROLATERAL LEADS.....T <-0.10mV, I aVL V2-V6
QTcB	592	. PROLONGED QT INTERVAL.....QTc >500mS
QTcF	531	. BASELINE WANDER IN LEAD(S) II,III,aVL,aVF
--AXIS--		
P	37	
QRS	-13	
T	-13	

- ABNORMAL ECG -

12 Lead; Standard Placement Unconfirmed Diagnosis



Device: Speed: 25 mm/sec Limb: 10 mm/mV Chest: 10.0 mm/mV F 60~ 0.15-150 Hz 100B CL P?